

Real-time Three-dimensional Echocardiographic Study of Ostium Secundum Inter-atrial Septum Defect

Clinical Case Portal

Date of publication:

28 Aug 2006

Topics: Congenital Heart Disease

Authors:

Badano, Luigi P.

Authors details:

MD, FESC, Pasquale Gianfagna, MD

Contact:

Cardiopulmonary Science Department
Azienda Ospedaliera- Universitaria di Udine
Udine, Italy*

[Email](#)

Case Report

A 13-year-old boy with heart murmur and right bundle branch block at resting electrocardiogram was studied at our echo-lab.

Video 1 :

[Oblique coronal \(frontal\) section viewed from the right atrium](#)



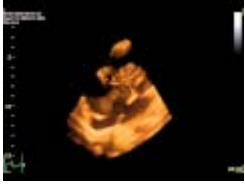

Video 2 :

[En-face view of the right surface of the interatrial septum](#)

