#### **EP CASE REPORT**

# First use of a rotating mechanical dilator sheath to extract an epicardial defibrillator lead from the pericardial space

## Vishal S. Mehta (1)<sup>1,2</sup>\*, Mark K. Elliott<sup>1,2</sup>, William Regan<sup>3</sup>, Jonathan M. Behar<sup>1</sup>, Eric Rosenthal<sup>3</sup>, and Christopher A. Rinaldi (1)<sup>1,2</sup>

<sup>1</sup>Department of Cardiology, Guy's and St Thomas' NHS Foundation Trust, London, UK; <sup>2</sup>School of Biomedical Engineering and Imaging Sciences, St Thomas' Hospital, King's College London, London SE1 7EH, UK; and <sup>3</sup>Department of Paediatric Cardiology, Evelina London Children's Hospital, London, UK

\*Corresponding author. E-mail address: vishal.mehta@kcl.ac.uk

A 39-year-old male presented with a device infection. A secondary prevention transvenous implantable cardioverter defibrillator (ICD) was implanted when the patient was 14 years old following ventricular fibrillation.

Transvenous systems were complicated by high defibrillation thresholds and repeated extractions of failing leads. When his fourth system failed 20 years later, rather than a

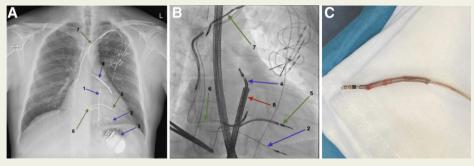

further extraction, he had a subcutaneous ICD (Emblem, Boston Scientific, Marlborough, MA, USA) implanted. This was complicated by persistent myopotential sensing so a decision was made to implant a new system. After a percutaneous subxiphoid puncture, an epicardial system with a single-coil transvenous lead (Sprint Quatro, Medtronic, MN, USA) was placed in the posterior pericardium and attached to the atrial epicardium, a single coil (Transvene, Medtronic, MN, USA) placed subcutaneously and parasternally, and a Capsurefix 5076 (Medtronic, MN, USA) pace-sense lead placed via a subclavian puncture, were all tunnelled to a new generator (Evrea, Medtronic, MN, USA) in a subrectus pocket.

Two years later, positron emission tomography (PET)/computed tomography (CT) imaging confirmed infection of the abdominal generator with extension to the proximal portions of the pericardial shock lead and transvenous lead (*Panel A*). A decision was made to perform a staged extraction, with the initial removal of the infected material as identified on PET–CT, with further extraction of the remaining transvenous material later.

To avoid a sternotomy, the infected leads were explanted in a hybrid operating theatre using a minimally invasive approach alongside the cardiothoracic team. A subxiphoid incision was performed and the generator removed. The parasternal coil and endocardial pacing lead were removed by manual traction. Blunt dissection enabled direct visualization of the pericardial space and the pericardial lead was inspected using a Convergent introducer sheath (Atricure, West Chester, OH, USA) and thoracoscope. The tip was not visualized due to adhesions within the pericardial space. Manual traction alone failed to remove the lead. A rotating dilator sheath (13F 545-513 Tightrail, Spectranetics, CO, USA) under direct visualization was used to successfully extract the pericardial lead (*Videos* S1-S3) with evidence of dense fibrous adhesions around the distal coil (*Panel C*). There was no evidence of peri- or myocardial trauma. The patient had an extraction of the two remaining ICD leads in the right ventricular apex and Coronary Sinus (CS), with some fragments remaining in the brachiocephalic vein, and successful implantation of a new transvenous ICD device (see Supplementary material online, *Figure* S1).

This is the first description of an epicardial shock lead extracted with a rotating mechanical cutting tool. Direct visualization with a thoracoscope allowed removal of this lead using a Tightrail sheath without complication, whilst avoiding a more invasive sternotomy, minithoractotomy, or thoracoscopy. As this was a complex case with an off-label use of the Tightrail sheath, this should be performed in high-risk settings, such as the hybrid operating theatre, with cardiothoracic support. Although the ICD lead had only been *in situ* in the pericardium for 2 years, dense adhesions prevented removal with manual traction, demonstrating the risk of encapsulation even with shorter lead dwell periods.<sup>1</sup> This is particularly important in the paediatric and younger adult population who are more likely to have epicardial leads.<sup>2</sup>

This case highlights the utility of specialized extraction tools for the removal of leads in the pericardial space, thereby preventing the need for sternotomy and avoiding myocardial or coronary artery injury.

© The Author(s) 2022. Published by Oxford University Press on behalf of European Society of Cardiology.

This is an Open Access article distributed under the terms of the Creative Commons Attribution License (https://creativecommons.org/licenses/by/4.0/), which permits unrestricted reuse, distribution, and reproduction in any medium, provided the original work is properly cited.

## **Supplementary material**

Supplementary material is available at Europace online.

## Funding

The work was supported by the Wellcome/EPSRC Centre for Medical Engineering (WT203148/Z/16/Z).

**Conflict of interest:** M.K.E. and V.S.M. have received fellowship funding from Abbott, outside of the submitted work. M.K.E. has received project funding from Rosetrees Trust, outside of submitted work. C.A.R. receives research funding and/or consultation fees from Abbott, Medtronic, Boston Scientific, and MicroPort, outside of the submitted work.

## References

- 1. Epstein AE, Kay GN, Plumb VJ, Dailey SM, Anderson PG. Gross and microscopic pathological changes associated with nonthoracotomy implantable defibrillator leads. *Circulation* 1998; **98**:1517–24. doi:10.1161/01.CIR.98.15.1517
- 2. Buiten MS, van der Heijden AC, Klautz RJM, Schalij MJ, van Erven L. Epicardial leads in adult cardiac resynchronization therapy recipients: a study on lead performance, durability, and safety. Heart Rhythm 2015; 12:533–9. doi:10.1016/j.hrthm.2014.11.004